# Obesity: Skin Problems and Care

Satellite Conference and Live Webcast Wednesday, May 23, 2012 2:00 – 4:00 p.m. Central Time

Produced by the Alabama Department of Public Health Video Communications and Distance Learning Division

# **Faculty**

Jacqueline Giddens, RN, MSN, WOCN, CWCCN
Clinical Nurse Consultant
Alabama Department of Public Health

#### **Bariatrics**

 Bariatrics /bar·i·at·rics/ (-e-ă triks) a field of medicine encompassing the study of overweight and its causes, prevention, and treatment

#### Skin is an ORGAN

- Did you know the skin is an organ?
  - -Largest organ
  - -Heaviest organ
    - 15% of body weight

#### Skin Is an ORGAN

- In a 150 pound person, the skin weighs about 12 pounds and can cover 18 square feet
- -These numbers increase with the obese patient

## **Skin Changes**

- Acanthosis Nigricans
  - -Dark patches
- Skin tags
- Stretch marks
- Stasis dermatitis
- Varicose veins

## **Acanthosis Nigricans**

- Presentation
  - Velvety, light-brown-to-black markings that occur in areas including the neck, armpits, groin, and under the breasts
- Treatment
  - -Weight loss
  - -Insulin control

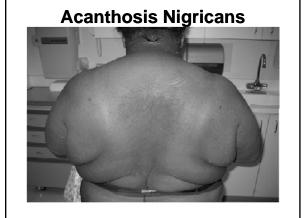

## **Acanthosis Nigricans**

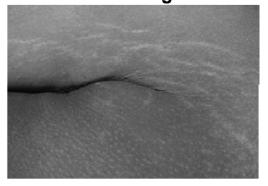

## **Skin Tags**

- Presentation
  - -Growths that stick out and may be connected to the skin with a narrow stock
    - The extra weight causes friction between the affected areas of skin

# **Skin Tags**

- Treatment
  - -Laser or surgical removal

#### **Stretch Marks**

- Presentation
  - Indented streaks that appear in the skin called striate, pink, reddish, or purplish
- Treatment
  - -Laser therapy
  - -Creams



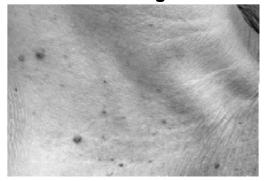

# **Stretch Marks**

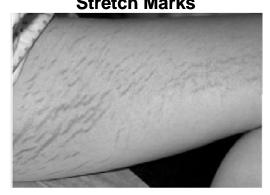

#### **Stasis Dermatitis**

- Presentation
  - -Darkening or redness of skin at the ankles or legs
  - -Itching
  - -Leg pains
  - -Skin lesion
  - -Skin appears thin, tissue-like

## **Stasis Dermatitis**

- -Skin irritation of the legs
- -Thickening of skin at the ankles or legs
- -Open sores, ulcers

#### **Stasis Dermatitis**

- Treatment
  - -Disease management
    - Compression for Venous Stasis Disease
    - Prevention of trauma to areas

#### **Stasis Dermatitis**

- -Open wounds
  - Topical antibiotics
  - Anti-fungals
  - Antimicrobial dressings

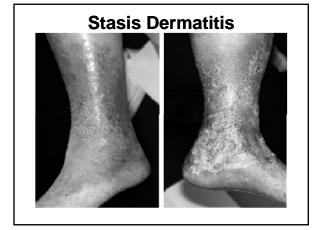

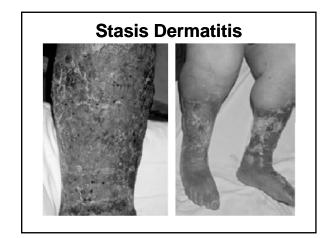

## **Varicose Veins**

- Presentation
  - -Swollen, enlarged veins that are raised above the skin's surface
    - Usually on the inside of the legs and backs of the calves

## **Varicose Veins**

- Treatment
  - Compression stockings
  - -Laser
  - -Surgery

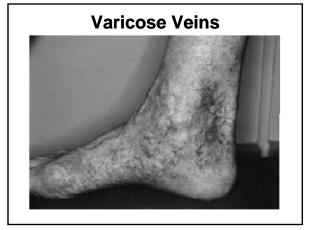

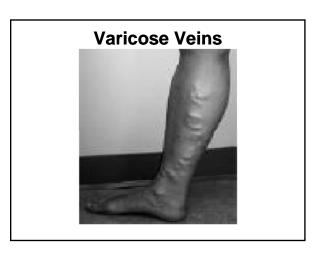

#### **Skin Infections**

- Candidiasis Albicans
- Cellulitis
- Folliculitis
- Erythrasma
- Tinea Cruris

#### **Candiasis**

- Presentation
  - -Itchy, red, or purple patch on the skin with lesions
  - -Fungal, yeast

## **Candiasis**

- Treatment
  - -Topical antifungal
    - Over the counter or prescription
  - -Oral antifungals
  - -IV antifungals

# **Candiasis**

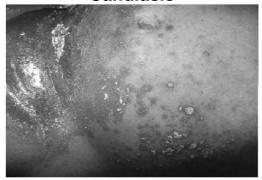

## **Candiasis**

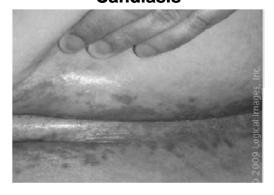

#### **Cellulitis**

- Presentation
  - -Cased by bacteria
  - -Pain, tenderness, redness, warmth, weepy
  - -Chills, shaking, muscle aches and sweating

#### **Cellulitis**

- Treatment
  - -Good hygiene
  - -Oral or IV antibiotics
  - -Wound care, if indicated

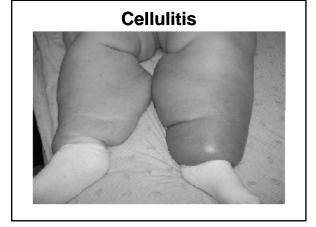

# **Cellulitis**

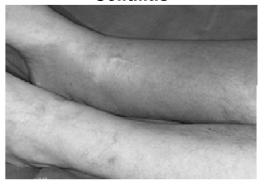

## **Folliculitis**

- Presentation
  - -Small to medium sized whiteheads around one or more of the hair follicles
  - -Redness around hair follicles
  - -Usually in patches

## **Folliculitis**

- Treatment
  - -Good hygiene
  - -Oral or IV antibiotics
  - -Topical antibiotics to support the oral or IV antibiotics

## **Folliculitis**

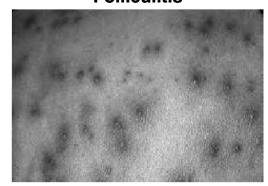

## **Folliculitis**

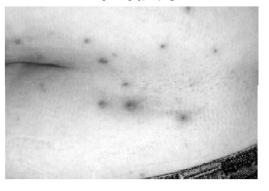

## **Erythrasma**

- Presentation
  - Raised, reddish brown, scaly, patches
  - -Itches
  - -Caused by bacterial infection
  - Appears between skin folds, groin, armpits, and knees
  - -Spreads if untreated

## **Erythrasma**

- Treatment
  - -Keep area dry
  - Wash with antibacterial soap and rinse well
  - -Topical antifungals, antibiotics, moisture barriers

## **Erythrasma**

- -Oral or IV antibiotics
  - Erythromycin or Azithromycin
- Photo-therapy with specialized lights

# **Erythrasma**

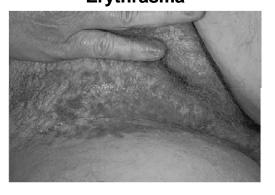

# **Erythrasma**

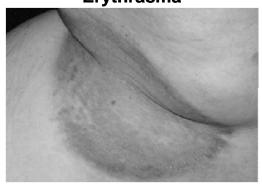

**Erythrasma** 

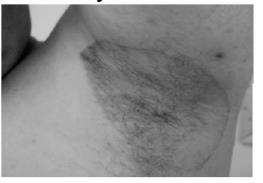

#### **Tinea Cruris**

- Presentation
  - -"Jock Itch"
  - -Red, patchy rash
  - -Found in groin areas
  - Fungal skin infection

## **Tinea Cruris**

- Treatment
  - -Topical antifungal
  - -Oral antifungal if needed
  - -Keep skin clean and dry

# **Tinea Cruris (Jock Itch)**

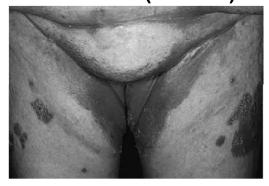

## Skin Care Basics: Obese Patient

- Good personal hygiene
- Prevention of friction
- Control moisture and perspiration
- Daily skin checks for breakdown or changes
- Prompt treatment of any open areas or rashes

## Lymphedema

- Presentation
  - -Fatigue
  - -Heavy, swollen limb
  - -Localized fluid accumulation
  - -Skin discoloration
  - Deformity
    - Elephantiasis

## Lymphedema

- Treatment
  - -Chronic (no cure)
  - -Weight loss
  - -Specialized
    - Exercise
    - Compression
    - Massage

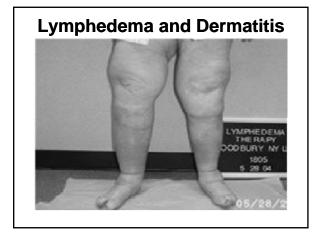

Lymphedema

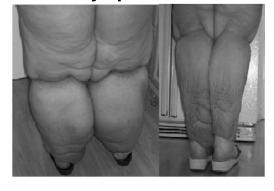

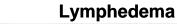

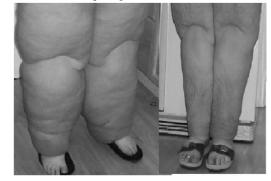

#### Resources

- http://www.amylhwilliams.com/
- http://www.obesityaction.org/
- http://skinipedia.org/skin-andobesity/index.html
- http://www.skinsight.com/adult/stasi sDermatitis.htm
- http://www.dermnet.com/